পপুলার ডায়াগনস্টিক সেন্টার লিঃ
POPULAR DIAGNOSTIC CENTRE LTD.

POPULAR
Thanthania, Sherpur Road (West Side of Bhai Pagla Mazar), Bogra, Tel: 69500-4 (Hunting), Fax: 69319
Head Office : Dhanmondi, Dhaka, Tel : 9669480, Fax : 8611634, E-mail : popular@popularbd.com

Identity No.	592956253	**Visit Date**	15 September, 2026
Patient Name	Shamsul	**Age / Sex**	75 / Male
History	N/A	**Instrument**	N/A
Referrer	Dr. Md. Nur-E-Azam, MD (Gastroenterology), MCPS (Medicine), MRCP (UK).		

ENDOSCOPIC PROCEDURE REPORT





Procedure : Video Sigmoidscopy

Indication : N/A

Medication : Emistat,algin

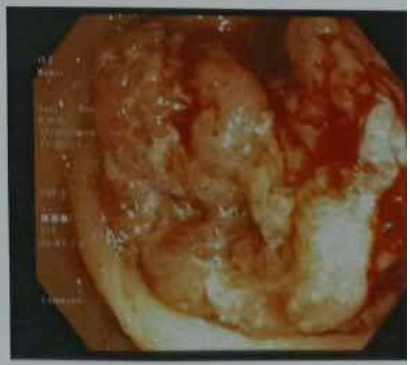


Video Colonoscopic Findings

Pre-medication	:	Pethidine 50 mg IV.
Perinanal area	:	Skin tags.
Anal Canal	:	Normal.
Colorectum	:	There is a proliferatve growth at 20 cm from anal verge. The lumen becomes narrowed. Scope could not pass through it.
Biopsy	:	Taken-06 (From growth).



Comment: Growth at recto-sigmoid colon suggestive of malignancy.



Dr. Md. Nur-E-Azam
MBBS, BCS (Health), MD (Gastroenterology), MCPS (Medicine), MRCP (UK),
Gastroenterology Department, SZMC & H, Bogura.

Developed by: T. H. RIYAD | www.bissoft.net | Distributed by: AL-FATAH INTERNATIONAL | Phone: +880-2-9676101 | Fax: +880-2-9676881 | Email: info@alfatah-b